

# Asian Journal of Research and Reports in Urology

3(4): 18-22, 2020; Article no.AJRRU.63699

# Experience in Kidney Transplantectomy with Temporary Iliac Arterial Occlusion for Bleeding Control in Patients with High Cardiological Risk – A Case Report

Diego Rodrigo Dametto<sup>1\*</sup>, Eric Martinez Lino<sup>1</sup>, Thiago da Silveira Antoniassi<sup>1</sup> and Pedro Francisco Ferraz Arruda<sup>1</sup>

<sup>1</sup>Department of Urology, São José do Rio Preto Medical School (FAMERP), São Paulo, Brazil.

#### Authors' contributions

This work was carried out in collaboration among all authors. Author DRD designed the study, managed the literature searches and wrote the first draft of the manuscript. All authors read and approved the final manuscript.

#### Article Information

Editor(s)

(1) Dr. Muhammad Ujudud Musa, Federal Medical Centre, Katsina, Nigeria.

Reviewers:

(1) Mahboobeh Khajeh, Shahroud University of Medical Sciences, Iran.
(2) Preksha Barot, GMERS Medical College, India.
Complete Peer review History: <a href="http://www.sdiarticle4.com/review-history/63699">http://www.sdiarticle4.com/review-history/63699</a>

Case Study

Received 06 October 2020 Accepted 12 December 2020 Published 19 December 2020

#### **ABSTRACT**

**Introduction:** Approximately 16% of transplanted kidneys require surgical removal which may occur in cases of graft intolerance syndrome, premature loss, chronic inflammation, recurrent infections and cancer. When indicated, the classic technique is the open nephrectomy that may represent mortality rates at around 6 to 14%, reaching as high as 38% in cases of the procedure. The objective is to report a case of renal transplantectomy with intraoperative use of an iliac intravascular balloon catheter to control bleeding in a high-risk patient. The information was through reviewing the medical record, photographic record during the procedure and reviewing the literature.

**Results:** In this current case, the temporary occlusion of the iliac artery by a vascular balloon catheter proved to be effective in controlling bleeding during graft removal in a patient at high surgical risk.

**Conclusions:** Mortality related to transplantectomy is high, especially in cases of acute indication for the procedure and blood loss is an independent factor associated with increased morbidity and

mortality and hospital stay. In this sense, the intraoperative use of a transient iliac intravascular balloon catheter in the reported case allowed for the control of bleeding during a graft nephrectomy in a high-risk surgical patient. Thus, there was a shortening of the surgical time, decreased need for transfusion, and safe anesthetic management, showing itself as an alternative in cases where surgical removal of the graft must be performed urgently.

Keywords: Transplantectomy; transplants; graft nephrectomy; intravascular; temporary arterial occlusion.

# 1. INTRODUCTION

Approximately 16% of transplanted kidneys require surgical removal that may occur in cases of graft intolerance syndrome, premature loss. chronic inflammation, recurrent infections and cancer [1-4]. When indicated, the classic technique is the open nephrectomy that may represent mortality rates around 6 to 14%, reaching as high as 38% in cases of the procedure [3-5]. We do not find reports in literature of the use of temporary arterial occlusion in kidney transplantectomy. The objective was to report a case of intraoperative use of iliac vascular balloon catheter to control surgical bleeding in a high risk patient with significant heart failure who underwent transplantectomy due to kidney graft infection. The information was obtained through a review of the medical record. a surgical photographic record to which the

patient was submitted, and a review of the literature.

#### 2. CASE PRESENTATION

Woman, 40 years old, kidney transplanted from a living donor in November 2011 due to acute renal failure (ARF) associated with acute systemic lupus erythematosus (SLE) during pregnancy. After 7 years, she evolved with graft loss due to glomerulosclerosis not related to reactivation of disease and need to return to hemodialysis, performed through Permicath®.

In April 2019, she presented a feverish condition due to bloodstream infection associated with the catheter. Even with broad-spectrum antibiotic use, the patient progressed with worsening of her clinical status, infection of the transplanted kidney (Fig. 1), and acute heart failure due to endocarditis with a 23% ejection fraction documented by an echocardiogram.

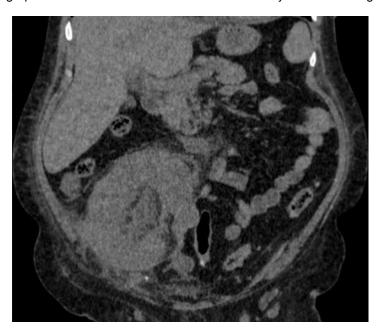

Fig. 1. Computer tomography scan of the abdomen with signs of infection in a transplanted kidney

Open renal transplantectomy was indicated due to the absence of improvement of the infection, performed with the intraoperative vascular control using a balloon catheter in the right external iliac artery - anastomosis site of the transplanted kidney - in order to reduce the risk

of bleeding. Surgical technique: a puncture was performed in the left common artery using Seldinger technique, passage of the introductors and positioning of a 7x40 mm Armed Balloon Catheter in the right external iliac artery confirmed by fluoroscopy (Figs. 2 and 3).

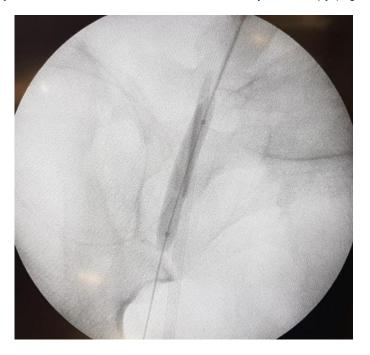

Fig. 2. Fluoroscopy: armed balloon catheter positioned in the right external iliac artery obliterating the renal artery of the transplanted kidney

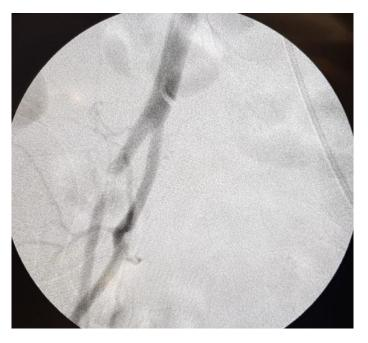

Fig. 3. Fluoroscopy after transplantectomy without signs of bleeding

The procedure ended with open transplantectomy that presented intense adhesion and difficult access to the renal hilum. At the slightest sign of bleeding, insufflation of the balloon catheter with temporary local hemostasis was performed, allowing ligature of renal hilum block and subsequent reinforcement with suture after removal of the graft. There was no significant bleeding during the procedure, or after removal of the vascular catheter.

## 3. DISCUSSION

The mortality rate related to renal transplantectomy is high, between 6 and 14%, especially in cases of acute indication for the procedure and blood loss is an independent factor associated with greater morbidity and mortality and hospital stay [1-3].

Renal artery embolization before transplantectomy has been used, facilitating the operative approach and reducing bleeding and the need for transfusion [6]. In addition, the technique is also an alternative to nephrectomy in patients with non-functioning allograft and intolerance syndrome to the graft [7,8].

However, we did not find any reports in the literature of temporary iliac artery occlusion in nephrectomy of the transplanted kidney. In obstetrics, this technique has increasingly become the key point as a prophylactic measure in bleeding due to placental accretion before conventional cesarean hysterectomy with significant risk of bleeding [9,10].

Transplantectomy has high mortality and morbidity rates, possibly due to graft fibrosis [3]. In this sense, the transient occlusion of the iliac artery by a vascular balloon catheter in the case reported allowed for bleeding control during graft nephrectomy in a high-risk surgical patients. Thus, there was a decrease in the surgical time, a decrease in the need for transfusion, and a safe anesthetic management, showing itself as an alternative in cases in which the surgical removal of the graft must be performed urgently.

# 4. CONCLUSION

In the present case, the temporary occlusion of the iliac artery by a vascular balloon catheter proved to be effective in controlling bleeding during graft removal in a patient at high surgical risk.

#### CONSENT

All authors declare that written informed consent was obtained from the patient (or other approved parties) for publication of this case report and accompanying images.

## ETHICAL APPROVAL

It is not applicable.

## **COMPETING INTERESTS**

Authors have declared that no competing interests exist.

#### **REFERENCES**

- Yeast C, Riley JM, Holyoak J, Ross Jr G, Weinstein S, Wakefield M. Use of preoperative embolization prior to transplant nephrectomy. International Brazilian Journal of Urology. 2016;42(1): 107-112.
- Antón-Pérez G, Gallego-Samper R, Marrero-Robayna S, Henríquez-Palop F, Rodríguez-Pérez JC. Transplantectomy following renal graft failure. Nefrologia. 2012;32(5):573-578.
- Takase HM, Contti MM, Nga HS, et al. Nephrectomy Versus Embolization of non-functioning renal graft: A systematic review with a proportional meta-analysis. Ann Transplant. 2018;23: 207-217.
- 4. González-Satué C, Riera L, Franco E, et al. Embolización percutánea del injerto renal afuncionante como alternativa terapéutica a la transplantectomía quirúrgica. Actas Urolológicas Españolas. 2000;24(4):319-324.
- Pham PT, Everly M, Faravardeh A, et al. Management of patients with a failed kidney transplant: Dialysis reinitiation, immunosuppression weaning, and transplantectomy. World J Nephrol. 2015; 4:148–159.
- 6. Neschis DG, Gutta R, Al-Qudah HS, et al. Intraoperative coil embolization reduces transplant nephrectomy transfusion requirement. Vasc Endovascular Surg. 2007;41(4):335-338.
- Larini P, Marcato C, Monaco D, et al. Percutaneous renal artery embolisation of non-functioning allograft. Preliminary experience. Radiol Med. 2005;110(5-6): 501-505.

- 8. Capocasale E, Larini P, Mazzoni MP, et al. Percutaneous renal artery embolization of nonfunctioning allograft: Preliminary experience. Transplant Proc. 2005;37(6): 2523-2524.
- Al-Hadethi S, Fernando S, Hughes S, Thakorlal A, Seruga A, Scurry B. Does temporary bilateral balloon occlusion of the common iliac arteries reduce the need for
- intra-operative blood transfusion in cases of placenta accretism?. J Med Imaging Radiat Oncol. 2017;61(3):311-316.
- 10. Qiu Z, Hu J, Wu J, Chen L. Prophylactic temporary abdominal aorta balloon occlusion in women with placenta previa accretism during late gestation. Medicine (Baltimore). 2017;96(46):8681.

Peer-review history:
The peer review history for this paper can be accessed here:
http://www.sdiarticle4.com/review-history/63699

<sup>© 2020</sup> Dametto et al.; This is an Open Access article distributed under the terms of the Creative Commons Attribution License (http://creativecommons.org/licenses/by/4.0), which permits unrestricted use, distribution, and reproduction in any medium, provided the original work is properly cited.